www.jassm.org

ScientificScholar [®] Knowledge is power



Systematic Review and Meta-analysis

Non-operative and operative management of posterior tibialis tendon dysfunction – A systematic review and meta-analysis

Vidhi Adukia¹, Rishi Trivedi¹, Linzy Houchen-Wolloff², Jitendra Mangwani³, Seth O'Neill³, Pip Divall⁴, Raju Vaishya⁵

Departments of ¹Trauma and Orthopaedics, and Clinical Education, ²Physiotherapy, University Hospitals of Leicester, ³School of Healthcare, ⁴Clinical Librarian, University Hospitals of Leicester, Leicester, United Kingdom, ⁵Department of Orthopaedics and Joint Replacement Surgery, Indraprastha Appollo Hospitals, New Delhi, India

ABSTRACT

Background and Aims: Posterior tibial tendon dysfunction (PTTD) is the most common cause of adult-acquired flatfoot deformity. Both non-operative and operative treatment modalities exist; however, there is no consensus on the optimal treatment. The aim was to systematically review the literature for outcomes following the treatment of PTTD.

Materials and Methods: Medline, Embase, and the Cochrane Library were searched between August 2020 and August 2021. Studies on the management of PTTD were identified and included those that explored non-operative modalities, such as physiotherapy, or operative modalities, such as flexor digitorum longus (FDL) transfer or the Cobb procedure. Only studies that reported pre- and post-operative functional and/or radiological outcome measures were included. The studies were analyzed for quality using the modified Coleman Methodology Score. A random effects model was used to evaluate the pooled outcome data.

Results: The search yielded 1795 and 129 studies for the non-operative and operative management of PTTD, respectively, of which 3/1795 and 15/129 studies were included. All 3 studies for the non-operative management of PTTD reported different orthotics and physiotherapy regimens. Orthoses along with stretching and strengthening exercises had more favorable outcomes (P < 0.0001) than orthoses and stretching alone (P = 0.02). 12/15 studies for the operative management of PTTD involved an FDL transfer, of which only one was a randomized controlled trial. The pooled mean difference (MD) was found to be significant for all assessed outcomes – American Orthopaedic Foot and Ankle Society (AOFAS) scores (MD = 41, P < 0.00001), talonavicular coverage angle (MD = 12.66, P < 0.001), lateral talometatarsal angle (MD = 7.17, P < 0.00001), and calcaneal pitch (MD = 4.09, P < 0.00001).

Conclusion: Orthoses with stretching and strengthening exercises have more favorable outcomes than orthoses and stretching alone. Both FDL transfer and the Cobb procedure improve functional and radiological outcomes and are viable options for the surgical management of PTTD. However, there is a lack of data, meaning that the superiority of one method over the other cannot be proven.

Keywords: Posterior tibialis tendon dysfunction, Adult acquired flatfoot deformity, Flexor digitorum longus tendon transfer, Cobb procedure, Orthoses, Talonavicular coverage angle

INTRODUCTION

Posterior tibialis tendon dysfunction (PTTD) is a degenerative condition characterized by pathological changes in the posterior tibialis tendon (PTT). This results in the collapse of the medial longitudinal arch, a valgus deformity of the hindfoot, and forefoot abduction.^[1] It is one of the most common causes of adult-acquired flatfoot deformity, and it is thought to affect at least 3% of the general population over the age of 40.^[2] Patients with PTTD often describe a history of trauma and present with progressive pain over the medial side of their foot and ankle. Clinical examination typically demonstrates tenderness over

the PTT, inability to perform a single heel raise, and weakness on testing the power of the PTT.^[3]

The Myerson modification of the Johnson and Strom classification is the most widely used system to classify the disease into four stages. Each stage represents a progressive deformity of the foot. In stage I, patients have PTTD with an intact medial longitudinal arch, whereas stage II includes patients with a flatfoot deformity and a flexible hindfoot deformity. In stage III, the hindfoot deformity becomes rigid. Stage IV involves deltoid ligament compromise, resulting in lateral tibiotalar arthritis in addition to the subtalar arthritis seen in stage III.^[4]

*Corresponding author: Rishi Trivedi, Department of Trauma and Orthopaedics, Leicester Royal Infirmary, Leicester, United Kingdom. rishijtrivedi@gmail.com Received: 02 September 2024 Accepted: 30 September 2024 EPub Ahead of Print: 22 January 2025 Published: 01 February 2025 DOI: 10.25259/JASSM_43_2024 Appendices available on: https:/dx.doi.org/10.25259/JASSM_43_2024

This is an open-access article distributed under the terms of the Creative Commons Attribution-Non Commercial-Share Alike 4.0 License, which allows others to remix, transform, and build upon the work non-commercially, as long as the author is credited and the new creations are licensed under the identical terms. ©2025 Published by Scientific Scholar on behalf of Journal of Arthroscopic Surgery and Sports Medicine

Management consists of anti-inflammatories, physiotherapy, and orthotics for patients with Stage I disease, whereas surgery is recommended for Stages II-IV. Surgery typically involves tendon transfers using the flexor digitorum longus (FDL) or anterior tibialis tendon and calcaneal osteotomies (medial displacement calcaneal osteotomy [MDCO], lateral column lengthening [LCL]) and other adjunctive procedures. Later stages of the disease require joint arthrodesis. There is, however, no consensus as to the most appropriate physiotherapy regimen, optimal orthotic, or most favorable surgical treatment, as evidenced by the multitude of options available.^[5]

We therefore performed a systematic review and metaanalysis of the available literature to evaluate the outcomes following various physiotherapy regimens, use of orthotics, and surgical procedures in patients with PTTD. Our aim was to determine if a particular physiotherapy regimen, orthotic, or surgical procedure was superior to the other.

MATERIALS AND METHODS

The systematic review and meta-analysis were conducted and reported in accordance with the standards set by the Preferred Reporting Items for Systematic Reviews and Metaanalyses (PRISMA) [Appendix 1 – PRISMA checklist].

A systematic literature search was conducted by an experienced clinical librarian. PubMed, Embase, Medline, CINAHL, and the Cochrane Central Register of Controlled Trials were searched from the inception of the databases until January 1st, 2022. The search terms included "posterior tibial tendon dysfunction," "adult acquired flatfoot deformity," "posterior tibial tendon insufficiency" AND "surgical" OR "physiotherapy," "orthotic," "brace," as separate terms. The papers were restricted to the English language as we did not have the means to translate papers written in other languages. Reference lists of all included studies were also examined to identify any potential studies that may have been missed in the search results.

Eligibility criteria

All clinical studies that assessed 20 or more patients with PTTD treated either operatively or non-operatively and reported radiological and/or patient-reported outcome measures (PROMs) pre- and post-intervention were included. Studies with fewer than 20 patients, case reports, cadaveric studies, review articles, technique tips, and expert opinions were excluded. Any studies which included patients under the age of 18 were also excluded.

Outcome measures

Radiological outcomes included calcaneal pitch, anteroposterior talonavicular coverage angle (TNCA), and lateral talus-first metatarsal angle, also known as Meary's angle. PROMs were in the form of the American Orthopaedic Foot and Ankle Society (AOFAS) Ankle-Hindfoot Scores or the foot function index (FFI).

Study selection

All titles and abstracts from the search results were independently reviewed by two authors (VA and RT) for inclusion in the study. Full texts of articles that met the eligibility criteria were then assessed by them for quality using the Modified Coleman Methodology Score [Appendix 2]. Data extracted included the number of patients treated, mean follow-up time, AOFAS scores, radiological outcomes, other PROMs, complications following treatment, and postoperative regimen.

Statistical analysis

Review Manager 5.4 by the Cochrane collaboration was used for data synthesis and analysis. Standardized mean differences were used to assess changes in the radiological outcomes and PROMs following either operative or non-operative management. The I^2 statistic was used to calculate heterogeneity in the studies, and a fixed-effects model was used unless the I^2 was >50%, in which case a random effects model was employed instead.

RESULTS

Non-operative management

For the non-operative management of PTTD, 1795 records were screened of which only 3 were identified as being suitable [Figure 1]. The study by Augustin *et al.*^[6] utilized only orthotics in the form of Arizona braces for patients with PTTD stages I–III, whereas the other 2 studies by Houck *et al.*^[7] and Kulig *et al.*^[8] incorporated stretching exercises and/or physiotherapy in addition to either ankle stirrups or a custom-made foot orthosis, respectively [Table 1].

While all three studies demonstrated an improvement in FFI scores in all domains (pain, disability, activity), direct comparisons were not possible as each study focused on a different orthotic and/or physiotherapy regimen. However, a greater treatment effect was seen for those patients who were given strengthening exercises, in particular eccentric exercises, in addition to wearing orthotics and/or stretching [Figures 2 and 3].

Operative management

For the surgical management of PTTD, 112 records were identified, of which 15 were included in the review [Figure 4]. All studies^[9-23] were case series except the one by Osman *et al.*^[23] which was a randomized controlled trial comparing MDCO with LCL in addition to an FDL tendon transfer. Twelve studies utilized FDL tendon transfers, while the remaining 3 used the Cobb procedure [Table 2]. In addition, all but 2 carried out additional soft tissue procedures (spring ligament plication [n = 6] and/or Achilles lengthening [n = 5]). The most commonly carried out bony procedure was an MDCO, followed by LCL. Post-operative regimens varied considerably in the studies, with patients being kept

Reference	Study type	No. of patients (feet)	M:F	PTTD Stage	Additional inclusion criteria	Exclusion criteria	Intervention (no. of feet)	Mean follow up	Outcome measures	MCMS
Augustin JF 2003	Case series	21 (27)	3:18	I, II, III		No other concomitant pathology e.g., Osteoarthritis	Arizona brace (27)	12 months	FFI SF36 AOFAS hindfoot score	49
Houck J 2015	RCT	36 (36)	8:28	II	Age >40 years Able to walk 15 m	Inflammatory arthritis Other foot conditions (e.g. hallux rigidus,	Ankle stirrup and medial longitudinal arch support+stretching exercises (17) Ankle stirrup and medial longitudinal arch support+stretching and strengthening exercises (19)	12 weeks	FFI	77
Kulig K 2009	RCT	36 (36)	8:28	Ι, ΙΙ		Fixed foot deformities Previous foot or ankle surgery Cardiovascular or	Custom made FO+stretching (12) Custom made FO+ stretching+concentric	12 weeks	FFI	72

RCT: Randomised controlled trial, SF-36: 36 item short form survey, MCMS: Modified Coleman Methodology Score, PTTD: Posterior tibialis tendon dysfunction, AOFAS: American orthopedic foot and ankle society, FO: Foot orthosis, FFI: Foot function index

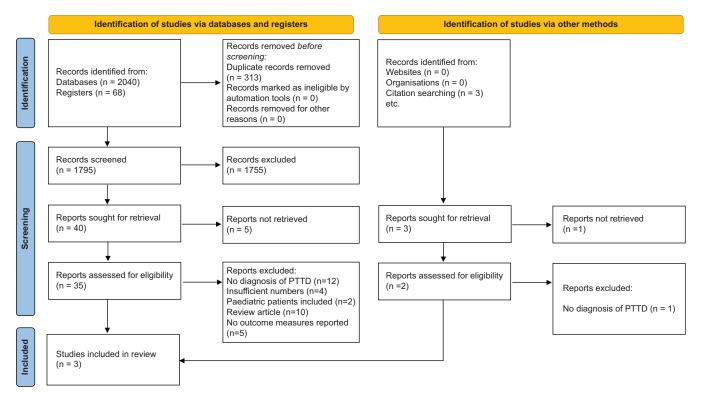

Figure 1: PRISMA 2020 flow diagram for new systematic reviews evaluating the non-operative management of posterior tibialis tendon dysfunction (PTTD).

Journal of Arthroscopic Surgery and Sports Medicine • Volume 6 • Issue 1 • January-June 2025 | 5

Reference	No. of Male/ patients female (feet)	Male/ female	Mean age PTTI (range) yrs stage	PTTD s stage	Other inclusion Ex criteria	Exclusion criteria	Main soft tissue procedure	Additional soft tissue procedure (s)	Bony procedure	MCMS
Robberecht J et al.	24 (25)	6/18	54	Ξ	Failed conservative None stated treatment Flexible hindfoot deformity No significant	one stated	FDL tendon transfer (n=25)	Spring ligament reefing (n=5)	MDCO (<i>n</i> =25) Accessory navicular bone excision (<i>n</i> =2)	42
Usuelli FG et al.	42 (42) 17/25	17/25	41 (19–74)	П	rthrosis servative ficant for vere	hindfoot arthrosis Failed conservative Active infection treatment Diabetes, RA, hemophilia, MRI significant for neurological, metabolic or PTTD autoimmune disease Lack of severe Previous surgery on affected	FDL transfer (<i>n</i> =42)		MDCO $(n=42)$ Cotton osteotomy (n=1)	58
Schuh R	49 (51)		59.9 (43-79) II	II (deformity root Failed conservative None stated	ot one stated	FDL transfer		MDCO (<i>n</i> =51)	64
et al. Niki H et al.	25 (26)	1/24	55.2 (42–71) II	П (treatment Failed conservative Infection treatment Diabetes MRI confirmation Arthropa for PTT nathology neuroarth	Infection Diabetes Arthropathy or	(n=51) FDL transfer (n=26)	(n=51) FDL transfer Spring ligament plication (n=26) $(n=10)$	MDCO (<i>n</i> =26)	21
Chadwick C at al	31 (31)	10/21	54.3 (42–70) II	II (one stated	FDL transfer		MDCO (<i>n</i> =31)	60
Silva MG <i>et al.</i>	40 (43)	11/32 (feet)	46.3 (18.9- IIb 73.5)	IIb	indfoot	None stated	FDL transfer (n=43)	FDL transfer Achilles lengthening $(n=43)$ MDCO $(n=43)$ ($n=43$) Lateral column ($n=43$)	MDCO (n=43) Lateral column lengthening (n=43)	70
Marks RM et al.	20 (20)	3/17	52.4	II, IIb	Failed conservative PTTD stage III treatment Prior flatfoot cc surgery Ankle or hindfo or fusion hip, knee or and DM. Inflamma	PTTD stage III Prior flatfoot corrective surgery Ankle or hindfoot arthritis or fusion Angular deformity involving hip, knee or ankle DM. Inflammatory arthritis	FDL transfer - g		MDCO $(n=20)$ Lateral column lengthening $(n=6)$	28
Myerson MS <i>et al.</i>	129	12/117	12/117 53 (34–75)	П	Failed conservative Infection, diabetes, treatment arthropathy, Flexible subtalar neuroarthropathy, joint with less than seropositive arthrit 15 degrees of fixed forefoot varus deformity	Infection, diabetes, arthropathy, neuroarthropathy, seropositive arthritis		FDL transfer Achilles lengthening $(n=26)$ MDCO $(n=129)$ $(n=129)$ Repair of spring ligament/ 1^{st} TMTJ fusion $(n=4)$ $(n=4)$ $(n=4)$ talonavicular capsuleHallux valgus $(n=46)$ correction $(n=5)$	MDCO $(n=129)$ 1 st TMTJ fusion (n=4) Hallux valgus correction $(n=5)$	63

Reference	No of Male/ patients female (feet)	Male/ female	Mean age] (range) yrs	PTTD stage	Other inclusion criteria	Exclusion criteria	Main soft tissue procedure	Additional soft tissue procedure (s)	Bony procedure	MCMS
Fayazi AH <i>et al.</i> Wacker JT	23 (23) 48 (48)	6/17 18/30	6/17 56 (33–81) II 18/30 61.3 (38–80) II	пп	Failed conservative None stated treatment Failed conservative None stated	None stated None stated	FDL transfer (<i>n</i> =23) FDL transfer	FDL transfer Achilles lengthening (n =16) MDCO (n =23) (n =23) FDL transfer MDCO	MDCO (<i>n</i> =23) MDCO	35 64
et al. Toolan BC et al.	36 (41) 15/21		54 (23–81) II	П	treatment Failed conservative] treatment	treatment Failed conservative No previous hindfoot treatment surgery	FDL transfer (<i>n</i> =41)	FDL transfer Achilles lengthening (<i>n</i> =41) (<i>n</i> =41) Young's suspension (<i>n</i> =9)	MDCO ($n=2$) Lateral column lengthening ($n=41$) 1 st TMTJ fusion ($n=29$) Naviculo- cuneiform	54
Madhav RT 43 (43) 6/37 <i>et al.</i>	43 (43)		57 (27–75) II	П	Failed conservative] treatment]	Failed conservative Fixed foot deformities treatment Degenerate subtalar joint Nueromuscular disorders Poor soft rissue quality	Cobb procedure (<i>n</i> =43)		Rose calcaneal osteotomy $(n=43)$ 1^{st} TMTJ fusion (n=2)	59
Osman AE et al.	42 (42)		21/21 49.6 (43–55) II	П	Failed conservative	ery o sse ata	FDL transfer (<i>n</i> =42)	FDL transfer Achilles lengthening (n =42) (n =42) Spring ligament plication (n =42)	MDCO $(n=22)$ Lateral column lengthening $(n=20)$	73
Knupp M et al.	22 (22) 10/12	10/12	49 (29–64) II	П	Flexible flatfoot	Fixed foot deformity Cobb Neuromuscular, connective procedure tissue disorders or OA ($n=22$)	Cobb procedure (<i>n</i> =22)	Deltoid ligament reconstruction $(n=17)$ Spring ligament repair (n=3)	Medial sliding osteotomy $(n=11)$ Calcaneal lengthening osteotomy $(n=3)$	47
Parsons S et al.	32 (32)	4/28	(44-66)	II	Failed conservative , treatment Flexible hindfoot deformity with forefoot supination less than 15 degrees	Failed conservative Ankle or midfoot OA treatment Flexible hindfoot deformity with forefoot supination less than 15 degrees	Cobb procedure (n=32)	Spring ligament repair (<i>n</i> =2)	Medial displacement calcaneal osteotomy (n=32)	57

Table 3: Post-operativ	ve regime in p	atients following surgical management.
Reference	No. of patients (feet)	Post-operative regime
Robberecht J <i>et al</i> .	24 (25)	NWB 6 weeks in below knee cast
Usuelli FG et al.	42 (42)	WBAT in boot for 4-6 weeks NWB 4 weeks in short leg cast Progressive WB from 6 weeks onwards
Schuh R <i>et al.</i>	49 (51)	NWB in equinovarus cast 2 weeks PWB for 4 weeks in a neutral cast
Niki H et al.	25 (26)	Not stated
Chadwick C <i>et al.</i>	31 (31)	Not stated
Silva MG <i>et al.</i>	40 (43)	NWB 2 weeks in plantigrade position
		WBAT in boot from 2 weeks onwards
Marks RM et al.	20 (20)	Not stated
Myerson MS	129	First 52 patients :
et al.		NWB in equinovarus cast 4 weeks
		Plantigrade cast or boot 4 weeks
		WBAT from 6 weeks onwards
		Next 77 patients:
		Cast for 2 weeks
		ROM exercises and WBAT
		in walker boot from 2 weeks
		onwards
Fayazi AH <i>et al.</i>	23 (23)	NWB 6 weeks
		WBAT following radiographic
		evidence of consolidation
Wacker JT <i>et al.</i>		NWB in equinovarus cast for
		2 weeks
		NWB in below knee cast in
		neutral position for 4 weeks WBAT from 6 weeks onwards
Toolan BC <i>et al.</i>	36 (41)	NWB in below knee cast 6
100iali DC ei ui.	30 (41)	weeks
		WBAT from 6 weeks onwards
Madhav RT <i>et al.</i>	43 (43)	NWB in below knee cast with
	15 (15)	plantigrade foot and hindfoot
		inversion for 2 weeks, changing
		to a more neutral NWB cast at
		2 weeks, and then at 4 weeks
		WB cast from 6 weeks onwards
		for a further 2 weeks
Knupp M et al.	22 (22)	NWB cast for 2 weeks
	()	FWB in neutral foot position
		cast from 2 weeks for 4 weeks
Parsons S et al.	32 (32)	TWB in below knee cast in
		slight equinus and hindfoot
		inversion for 4 weeks
		WBAT in neutral cast for
		4 weeks

(Contd...)

Table 3: (Continue	<i>d</i>).	
Reference	No. of patients (feet)	Post-operative regime
Osman AE et al.	42 (42)	NWB in splint for 2 weeks, following by a short leg cast for 4 weeks WBAT in walker boot from 6 weeks onwards
0 0	Total weight	eightbearing, PWB: Partial bearing, WBAT: Weightbearing as

non-weight bearing between 2 and 6 weeks, with the leg either in a cast or a boot [Table 3].

All studies demonstrated significant improvements in AOFAS scores and/or radiological outcomes (calcaneal pitch, Meary's angle, TNCA) [Table 4]. 12 studies reported significant improvements in AOFAS total scores, of which only 3 could be used for meta-analysis purposes, as the others did not report their standard deviations or standard errors of the mean [Figure 5]. Papers that used the Cobb procedure only provided the mean changes in the AOFAS hindfoot scores seen, without any information on their standard deviations or their standard errors of the mean, and therefore, a comparison could not be made between the Cobb procedure and FDL tendon transfer.

Seven papers reported Meary's angle and calcaneal pitch, whereas 6 described changes in the TNCA [Figures 6-8].

DISCUSSION

We performed a systematic review and meta-analysis on the outcomes following non-operative management and operative management (using either FDL tendon transfer or the Cobb procedure) for patients with PTTD. Our analysis suggests that both orthotics and physiotherapy can be used to treat early stages of PTTD, and surgical options involving either an FDL transfer or the Cobb procedure are viable options in combination with other soft tissue and/or bony procedures for later stages of the disease.

Despite the high prevalence of PTTD, few guidelines exist for the non-surgical management of stage I and II disease. The pathogenesis behind acquired flat foot deformity was thought to involve an inflammatory process around the PTT, resulting in tendinitis or tenosynovitis. However, recent studies suggest that the changes are secondary to a degenerative process.^[8] Considering this, the non-operative management of PTTD has historically consisted of pain management while correcting the progressive deformity. Multiple orthotics exist for flatfeet, including the University of California Biomechanics Laboratory foot orthosis, solid ankle foot orthosis (AFO), and ankle braces; however, Augustin *et*

Reference	No of	Mean follow-up	AOFAS		Radiological outcomes		Complications
	patients (feet)	(range) months		Calcaneal pitch (degrees)	LTMA (degrees)	TNCA (degrees)	
Robberecht J <i>et al.</i>	24 (25)	26.4 (20.3–32.6)	Pre-op 44.8 (29.6–60.0) Post-op 67.8 (49.9–85.7) P=0.031	Pre-op 15.8 (13.0–18.6) Post-op 17.5 (15.0–20.0) P=0.001	Pre-op 15.9 (11.6–20.1) Post-op 6.3 (2.7–9.9) P<0.001	Pre-op 22.9 (18.4–27.3) Post-op 6.8 (2.9–10.7) P<0.001	Superficial wound infection $(n=3)$ Surgery for removal of hardware $(n=5)$ Other joint arthrosis
Usuelli FG et al.	42 (42)	24 (18-31)		Pre-op 16.5 +/- 4.6 Post-op 19.1 +/- 5.0 P<0.01	Pre-op 11.5 +/- 6.2 Post-op 7.0 +/- 5.7 P<0.01		Superficial wound infection $(n=1)$ Lateral heel naraesthesis $(n=4)$
Schuh R et al.	49 (51)	48 (12–146)	Pre-op 39.0 (25.0-78.0) Post-op 91.0 (77.0-100.0) P<0.001				Superficial wound infection $(n=1)$ Sural nerve lesion (n=2) Reoperation due to hindfoot varus develonment $(n=1)$
Niki H <i>et al.</i>	25 (26)			Pre-op 13.3 +/- 4.1 Post-op 16.9 +/- 4.2 <i>P</i> =Not stated	Pre-op 23.7 +/- 8.8 Post-op 14.0 +/- 6.7 P<0.005	Pre-op 30.8 +/- 5.1 Post-op 27.1 +/- 5.6 P=Not stated	Superficial wound infection $(n=2)$ Lateral heel paresthesia $(n=4)$
Chadwick C et al.	31 (31)	182.4 (136.8–198)	Pre-op 48.8 Post-op 90.3 (54–100) P<0.001				Revision surgery ($n=2$) Pain around metalwork ($n=5$) Superficial wound infection ($n=3$) DVT/PE ($n=2$) Sural nerve lesion ($n=1$)
Silva MGAN <i>et</i> al.	40 (43)	24	Pre-op 47.2 Post-op 83.1 P<0.001	Pre-op 8.4 Post-op 18.7 P=Not stated	Pre-op 14.0 Post-op 1.3 <i>P</i> =Not stated	Pre-op 35.6 Post-op 9.6 P=Not stated	Deep wound infection $(n=1)$ Sural nerve lesion (n=1)
Marks RM et al.	20 (20)	14.4 +/- 6.5		Pre-op 14 +/- 5 Post-op 20 +/- 5.0 P<0.05	Pre-op 15.0 +/- 10.0 Post-op 12.0 +/- 12.0 P<0.05		Not stated

Journal of Arthroscopic Surgery and Sports Medicine • Volume 6 • Issue 1 • January-June 2025 | 9

ReferenceNo of patients (feet)Myerson129 (129)							
		Mean tollow-up	AOFAS		Radiological outcomes		Complications
		(range) months		Calcaneal pitch (degrees)	LTMA (degrees)	TNCA (degrees)	
	129 62 (129)	62.4 (36–146)			Pre-op 27 (9-45) Post-op 12 (0-33) P<0.05	Pre-op 37 (7-57) Post-op 16 (0-45) P=0.017	Revision surgery ($n=3$) Sural nerve lesion ($n=3$) Superficial wound infection ($n=5$) Medial plantar
Fayazi AH 23 et al.	23 (23)	35 +/- 7	Pre-op 50.0 (27.0–85.0) Post-op 89.0 (70.0–100.0)				(c=n) scattoring
Wacker JT 48 et al.	48 (48) 5	51 (38–62)	Pre-op 48.8 Pest-op 88.5 P=Not stated				Revision surgery (n=2) Pain due to metalwork requiring removal $(n=5)$ Superficial wound infections $(n=3)$ Sural nerve lesion (n=1) Numbness around scars $(n=6)$ DVVT DBC $(n=2)$
Toolan BC 36 et al.	36 (41) 3	34 (24–50)		Pre-op 13 +/- 6 Post-op 21 +/- 6 P<0.0001	Pre-op 23 +/- 14 Post-op 8 +/- 8 P<0.0001	Pre-op 36 +/- 11 Post-op 12 +/- 11 P<0.0001	Non-union $(n=8)$ Further procedures including removal of metalwork, revision surgery for non-union, loss of
Madhav RT 43 (43) et al.		51.4 (10–83)	Pre-op 58.0 Post-op 85.0 P<0.0001				correction $(n=2)$ Partial nerve injuries (n=2) Minor oozing from wounds $(n=4)$ Removal of metalwork $(n=6)$ Subtalar joint OA development $(n=2)$

Table 4: (Continued).	ntinued).						
Reference	No of	Mean follow-up	AOFAS		Radiological outcomes		Complications
	patients (feet)	(range) months		Calcaneal pitch (degrees)	LTMA (degrees)	TNCA (degrees)	
Knupp M et al.	22 (22)	24 (12–46)	Pre-op 53.2 (40.0–68.0) Post-op 88.5 (78.0–94.0) P=Not stated				Wound healing problems $(n=1)$ Loss of sensation medial aspect of foot (n=1) Revision surgery
Parsons S et al.	32 (32)	61.2 (36–86.4)	Pre-op 52.2 (38.0–70.0) Post-op 89.0 (76.0–94.0) P=Not stated				Superficial wound infection $(n=1)$ Medial plantar nerve dysesthesia $(n=1)$
Osman AE 42 (42) et al.	42 (42)	12		Pre-op 12.36 and 11.65 for MDCO and LCL respectively Post-op 13.95 and 17.0 for MDCO and LCL respectively P=0.006 and<0.001 respectively	Pre-op 15.73 and 15.85 for MDCO and LCL respectively Post-op 10.36 and 8.55 for MDCO and LCL respectively P=0.001 and<0.001 respectively	Pre-op 25.82 and 27.55 for MDCO and LCL respectively Post-op 19.05 and 13.70 for MDCO and LCL respectively P <0.001	Metalwork removal surgery (<i>n</i> =11) Wound dehiscence (<i>n</i> =1)
AOFAS: Amer MDCO: Medi	rican Orthopae al displacement	dic Foot and Ankle Soc t calcaneal osteotomy, I	ciety, LTMA: Lateral talo. LCL: Lateral column leng	AOFAS: American Orthopaedic Foot and Ankle Society, LTMA: Lateral talometatarsal angle, TNCA: Talonavicular coverage angle, DVT: Deep vein thrombosis, PE: Pulmonary embolism, MDCO: Medial displacement calcaneal osteotomy, LCL: Lateral column lengthening, OA: Osteoarthritis	ular coverage angle, DVT: Dee	p vein thrombosis, PE: Pulmon	lary embolism,

	Post	interventi	on	Pre	Interventio	on		Std. Mean Difference	Std. Mean Difference
Study or Subgroup	Mean	SD	Total	Mean	SD	Total	Weight	IV, Random, 95% CI	IV, Random, 95% CI
Augustin JF 2003	0	0	0	0	0	0		Not estimable	
Houck J 2015	14	7.7798	17	26	9.7247	17	52.0%	-1.33 [-2.08, -0.58]	
Kulig K 2009	21.2	17.3128	12	30.5	17.6275	12	48.0%	-0.51 [-1.33, 0.30]	
Total (95% CI)			29			29	100.0%	-0.94 [-1.74, -0.14]	•
Heterogeneity: Tau ² = Test for overall effect:				P = 0.15)); I² = 52%			-	-4 -2 0 2 4 Treatment better No treatment better

Figure 2: Orthotics and stretching show some improvement in foot function index scores. SD: Standard deviation; Std.: Standard, CI: Confidence interval, IV: Inverse variance, df: Degrees of freedom, Z: Z score.

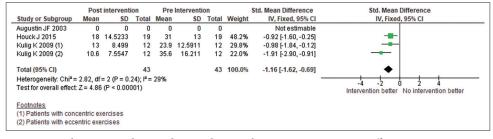

Figure 3: Orthotics, stretching and strengthening show a greater treatment effect in FFI scores, most markedly in those who did eccentric exercises. SD: Standard deviation; Std.: Standard, CI: Confidence interval, IV: Inverse variance, df: Degrees of freedom, Z: Z score.

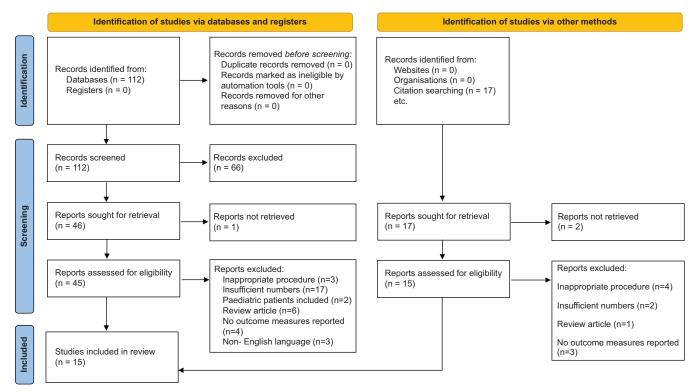

Figure 4: PRISMA 2020 flow diagram for new systematic reviews evaluating the operative management of posterior tibialis tendon dysfunction.

al.^[6] described the successful use of the Arizona AFO brace in the non-operative management of PTTD. The Arizona AFO brace is designed to slide into patients' shoes and extends from the midshaft of the tibia to the metatarsal heads. In the study, 21 patients with PTTD were fitted with custom-made Arizona AFOs and evaluated over a two-year period.

Approximately 90% of patients reported decreased pain and increased function, which was similar to the findings by Lin JL *et al.*^[24] who demonstrated that surgery was avoided in 69.7% of individuals with PTTD who wore a custom-designed AFO. Our study suggests that eccentric exercises appear to have a bigger impact on alleviating symptoms and

		Pre-op			Post-op			Std. Mean Difference	Std. Mean Difference
Study or Subgroup	Mean	SD	Total	Mean	SD	Total	Weight	IV, Random, 95% CI	IV, Random, 95% Cl
Fayazi 2002	50	14	21	89	10	21	24.9%	-3.15 [-4.08, -2.22]	-
Osman 2021 (1)	44.8	11.2	20	85.95	11.2	20	24.5%	-3.60 [-4.64, -2.56]	
Osman 2021 (2)	42.73	12.1	22	88.68	12.5	22	24.6%	-3.67 [-4.67, -2.67]	
Robberecht 2021	44.8	35.9965	25	67.8	42.3906	25	26.0%	-0.58 [-1.14, -0.01]	-
Total (95% CI)			88			88	100.0%	-2.72 [-4.46, -0.97]	•
Heterogeneity: Tau ² = Test for overall effect:				(P < 0.1	00001); l² :	= 94%			-10 -5 0 5 10 Favours Post-op Favours Pre-op
Footnotes (1) LCL (2) MDCO									

Figure 5: American Orthopaedic Foot and Ankle Society hindfoot scores pre-operatively versus postoperatively. MDCO: Medial displacement calcaneal osteotomy, LCL: Lateral column lengthening, SD: Standard deviation; Std.: Standard, CI: Confidence interval, IV: Inverse variance, Z: Z score, df: Degrees of freedom.

		Pre-op		F	Post-op		3	Std. Mean Difference	Std. Mean Difference
Study or Subgroup	Mean	SD	Total	Mean	SD	Total	Weight	IV, Random, 95% CI	IV, Random, 95% CI
Marks 2009	15	10	21	12	12	21	15.1%	0.27 [-0.34, 0.87]	+
Niki 2012	23.7	8.8	30	14	6.7	30	15.3%	1.22 [0.67, 1.78]	-
Osman 2021 (1)	15.73	1.5	22	10.36	1.1	22	13.3%	4.01 [2.95, 5.07]	
Osman 2021 (2)	15.85	1.1	20	8.55	0.9	20	10.1%	7.12 [5.36, 8.88]	
Robberecht 2021	15.9	10.1832	25	6.3	8.5255	25	15.2%	1.01 [0.41, 1.60]	
Toolan 1999	26	12	41	10	9	41	15.5%	1.49 [1.00, 1.99]	-
Usuelli 2018	11.5	6.2	42	7	5.7	42	15.6%	0.75 [0.31, 1.19]	-
Total (95% CI)			201			201	100.0%	1.98 [1.07, 2.89]	•
Heterogeneity: Tau ² =	1.33; C	hi ² = 85.53	8, df = 6	(P < 0.0	00001); P	= 93%			
Test for overall effect	Z = 4.27	(P < 0.00	01)						-10 -5 0 5 10 Favours pre-op Favours post-op
Footnotes (1) MDCO (2) LCL									

Figure 6: Calcaneal pitch angles pre-operatively versus post-operatively. MDCO: Medial displacement calcaneal osteotomy, LCL: Lateral column lengthening, SD: Standard deviation; Std.: Standard, CI: Confidence interval, IV: Inverse variance, Z: Z score, df: Degrees of freedom.

		Pre-op		F	Post-op			Std. Mean Difference	Std. Mean Difference
Study or Subgroup	Mean	SD	Total	Mean	SD	Total	Weight	IV, Random, 95% CI	IV, Random, 95% CI
vlarks 2009	14	5	21	20	5	21	13.3%	-1.18 [-1.84, -0.52]	
Viki 2012	13.3	4.1	30	16.9	4.2	30	15.0%	-0.86 [-1.39, -0.33]	
Osman 2021 (1)	12.36	3.1	22	13.95	2.2	22	14.0%	-0.58 [-1.19, 0.02]	
)sman 2021 (2)	11.65	1.6	20	17	2.8	20	11.3%	-2.30 [-3.12, -1.48]	
Robberecht 2021	15.8	6.7833	25	17.5	6.0565	25	14.6%	-0.26 [-0.82, 0.30]	
oolan 1999	13	6	41	21	6	41	15.6%	-1.32 [-1.80, -0.84]	
Jsuelli 2018	16.5	4.6	42	19.1	5	42	16.2%	-0.54 [-0.97, -0.10]	
otal (95% CI)			201			201	100.0%	-0.96 [-1.38, -0.53]	◆
leterogeneity: Tau ² =	= 0.24; C	hi ² = 23.7	4, df =	6 (P = 0	.0006); 12	= 75%			
est for overall effect	Z= 4.42	? (P < 0.0	0001)						Favours post - op Favours pre - op
Tootnotes 1) MDCO 2) LCL									

Figure 7: Lateral talometatarsal angles pre-operatively versus post-operatively. MDCO: Medial displacement calcaneal osteotomy, LCL: Lateral column lengthening, SD: Standard deviation; Std.: Standard, CI: Confidence interval, IV: Inverse variance, Z: Z score, df: Degrees of freedom.

	Pre-op			Post-op			Std. Mean Difference		Std. Mean Difference
Study or Subgroup	Mean	SD	Total	Mean	SD	Total	Weight	IV, Random, 95% CI	IV, Random, 95% CI
Niki 2012	30.8	5.1	30	27.1	5.6	30	21.4%	0.68 [0.16, 1.20]	
Osman 2021 (1)	25.82	5.9	22	19.05	3.2	22	20.0%	1.40 [0.74, 2.07]	
Osman 2021 (2)	27.55	6.1	20	13.7	2.2	20	17.2%	2.96 [2.04, 3.88]	
Robberecht 2021	22.9	10.9017	25	6.8	9.4481	25	20.3%	1.55 [0.91, 2.19]	
Toolan 1999	36	11	41	12	11	41	21.2%	2.16 [1.61, 2.71]	
Total (95% CI)			138			138	100.0%	1.71 [1.00, 2.41]	•
Heterogeneity: Tau ² = 0.54; Chi ² = 24.56, df = 4 (P < 0.0001); l ² = 84%									
Test for overall effect: Z = 4.73 (P < 0.00001) -4 -2 0 2 Favours pre - op Favours post									
Footnotes (1) MDCO (2) LCL									

Figure 8: Talonavicular coverage angles pre-operatively versus post-operatively. MDCO: Medial displacement calcaneal osteotomy, LCL: Lateral column lengthening, SD: Standard deviation; Std.: Standard, CI: Confidence interval, IV: Inverse variance, Z: Z score, df: Degrees of freedom.

improving quality of life when compared with stretching and/ or concentric exercises in the non-operative management of PTTD. In concentric contraction, muscle fibers shorten under load while they elongate in eccentric contraction.^[25] Eccentric calf muscle training is a well-established technique for improving muscle strength and power, with the theory being that progressive eccentric loading causes a stress reaction on muscle tissue, which in turn improves tolerance and helps avoid future injury,^[26,27] a principle that was utilized by Kulig et al.^[8] when they carried out a randomized controlled trial in patients with PTTD. The first arm of the trial had patients wearing custom orthoses and performing stretching exercises. Patients in the second arm additionally carried out concentric exercises, with those in the third arm doing eccentric exercises on top of stretching and wearing an orthosis. Their results showed that while the FFI improved in all 3 groups, the largest improvement was seen in patients carrying out eccentric tibialis posterior tendon exercises.

Unfortunately, a large part of any physiotherapy or orthotic regimen is patient compliance, which ultimately determines the effectiveness of the treatment program. Houck *et al.*^[7] examined PTT force production in plantar flexion and forefoot adduction at baseline and at 6 and 12 weeks following isotonic strengthening exercises against band resistance. This was in comparison to a group who participated in tendon stretching exercises only. Both groups wore orthotics in conjunction, and both exercise programs were home-based. Although improvements were seen in both pain and function, minimal differences were noted between treatment groups. The results identify the importance of patient adherence to a specific exercise program. Without close supervision, actual load may not be adequate to elicit changes in musculotendinous strength.^[28]

In our study, 12 of the 15 studies for the surgical management of PTTD involved transfer of the FDL tendon, of which only 1 study was a randomized controlled trial. In the majority of cases, patients underwent an MDCO followed by harvesting of the FDL tendon and transferring it to the navicular. Other procedures carried out at the same sitting included LCL, cotton osteotomy, Achilles tendon lengthening, spring ligament repair, and deltoid ligament reconstruction.^[9-19,23] The variety of soft tissue and bony procedures that can be carried out to correct a flatfoot deformity indicates not only how complex the disease process is but also demonstrates that surgery for planovalgus foot correction has to be customized for each individual patient. The decision to add additional soft tissue and bony procedures depends on the degree of correction that is achieved following the initial calcaneal osteotomy and FDL transfer.

The Cobb procedure offers an alternative to the FDL tendon transfer using the tibialis anterior tendon instead, which is split, with the lateral half of the tendon being harvested and utilized to either reinforce or reconstruct the PTT. This, too is often combined with additional soft tissue and bony procedures to correct the planovalgus foot deformity. The studies included in this review demonstrate that the results in terms of improvement in PROMs and radiological outcomes are equivalent to those of patients undergoing an FDL tendon transfer. The advantage of the Cobb procedure over the FDL transfer is that it involves making a bony tunnel in the medial cuneiform and passing the harvested split tibialis anterior tendon to the plantar aspect through it, after which it is sutured to the remnant of the PTT. This avoids having to drill through the navicular, which is routinely done when using the FDL tendon, which, in theory, allows the surgeon to carry out a spring ligament repair or reconstruction without any limitations if needed.^[29] Furthermore, Knupp and Hintermann^[21] tested the power of the tibialis anterior tendon in the 22 patients included in their study and found that none had decreased tibialis anterior power compared to the contralateral foot. The main drawback of the procedure, however, is that the peroneal tendons can overcome the stabilization provided by the harvested tibialis anterior tendon, causing a recurrence of the planovalgus deformity of the foot.^[30]

The biggest limitation of this review is the heterogeneity of the included studies, starting from the patient population (age ranging from 18.9 to 81 years), surgical technique, postoperative rehabilitation, and follow-up duration. Moreover, a large number of patients had additional soft tissue and bony procedures performed concurrently (spring ligament plication, Achilles tendon lengthening), and it is difficult to quantify the effect that those procedures may have had on the PROMs and radiological outcomes.

CONCLUSION

This study demonstrates that the non-operative treatment of PTTD with orthoses along with stretching and strengthening exercises has more favorable outcomes than orthoses and stretching alone. Both FDL transfer and the Cobb procedure improve functional and radiological outcomes and are viable options for the surgical management of PTTD. However, this study identifies the lack of data available, especially for the Cobb procedure. Few large-scale randomized controlled trials exist, meaning the superiority of one method over the other cannot be proven. Ultimately, the goal of surgery is to correct the deformity to allow patients to have a shoe-able, pain-free foot, and the decision as to whether the Cobb procedure or FDL tendon transfer is performed must be determined by the surgeon, depending on each individual patient. This study highlights the lack of high-quality published literature on the management of PTTD and the need for randomized controlled trials in the future.

Author contributions: VA and RT: Writing of the paper and data analysis; LHW and SO'N: Data analysis and methodology; JM: Design of the paper and overall lead; PD: Literature review and data analysis; RV: Design of paper. All the authors were involved

in conceptualization, literature search, design, data analysis, manuscript writing, editing, and final approval.

Ethical approval: Institutional Review Board approval is not required.

Declaration of patient consent: Patient's consent is not required as there are no patients in this study.

Financial support and sponsorship: Nil.

Conflicts of interest: There are no conflicts of interest.

Use of artificial intelligence (AI)-assisted technology for manuscript preparation: The authors confirm that there was no use of artificial intelligence (AI)-assisted technology for assisting in the writing or editing of the manuscript and no images were manipulated using AI.

REFERENCES

- 1. Abousayed MM, Alley MC, Shakked R, Rosenbaum AJ. Adult acquired flatfoot deformity: Etiology, diagnosis, and management. JBJS Rev 2017;5:e7.
- Kohls-Gatzoulis J, Woods B, Angel JC, Singh D. The prevalence of symptomatic posterior tibialis tendon dysfunction in women over the age of 40 in England. Foot Ankle Surg 2009;15:75-81.
- Mann RA. Posterior tibial tendon dysfunction. Treatment by flexor digitorum longus transfer. Foot Ankle Clin 2001;6:77-87.
- Aronow MS. Tendon transfer options in managing the adult flexible flatfoot. Foot Ankle Clin 2012;17:205-26.
- Didomenico L, Stein DY, Wargo-Dorsey M. Treatment of posterior tibial tendon dysfunction without flexor digitorum tendon transfer: A retrospective study of 34 patients. J Foot Ankle Surg 2011;50:293-8.
- Augustin JF, Lin SS, Berberian WS, Johnson JE. Nonoperative treatment of adult acquired flat foot with the Arizona brace. Foot Ankle Clin 2003;8:491-502.
- Houck J, Neville C, Tome J, Flemister A. Randomised controlled trial comparing orthosis augmented by either stretching or stretching and strengthening for stage II tibialis posterior tendon dysfunction. Foot Ankle Int 2015;36:1006-16.
- Kulig K, Reischl SF, Pomrantz AB, Burnfield JM, Mais-Requejo S, Thordarson DB, *et al.* Nonsurgical management of posterior tibial tendon dysfunction with orthoses and resistive exercise: A randomised controlled trial. Phys Ther 2009;89:26-37.
- Robberecht J, Oddy MJ. Limited plantar incision for flexor digitorum longus tendon harvest in surgical treatment of tibialis posterior tendon insufficiency. Foot Ankle Surg 2021;27:15-9.
- Usuelli FG, Di Silvestri CA, D'Ambrosi R, Maccario C, Tan EW. Return to sport activities after medial displacement calcaneal osteotomy and flexor digitorum longus transfer. Knee Surg Sports Traumatol Arthrosc 2018;26:892-6.
- Schuh R, Gruber F, Wanivenhaus A, Hartig N, Windhager R, Trnka HJ. Flexor digitorum longus transfer and medial displacement calcaneal osteotomy for the treatment of stage II posterior tibial tendon dysfunction: Kinematic and functional results of fifty one feet. Int Orthop 2013;37:1815-20.
- Niki H, Hirano T, Okada H, Beppu M. Outcome of medial displacement calcaneal osteotomy for correction of adult - acquired flatfoot. Foot Ankle Int 2012;33:940-6.
- Chadwick C, Whitehous SL, Saxby TS. Long term follow up of flexor digitorum longus transfer and calcaneal osteotomy for stage II posterior tibial tendon dysfunction. Bone Joint J 2015;97:346-52.

- Silva MG, Tan SH, Chong HC, Su HC, Singh IR. Results of operative correction of grade IIB tibialis posterior tendon dysfunction. Foot Ankle Int 2015;36:165-71.
- Marks RM, Long JT, Ness ME, Khazzam M, Harris GF. Surgical reconstruction of posterior tibial tendon dysfunction: Prospective comparison of flexor digitorum longus substitution combined with lateral column lengthening or medial displacement calcaneal osteotomy. Gait Posture 2009;29:17-22.
- Myerson MS, Badekas A, Schon LC. Treatment of stage II posterior tibial tendon deficiency with flexor digitorum longus tendon transfer and calcaneal osteotomy. Foot Ankle Int 2004;25:445-50.
- Fayazi AH, Nguyen HV, Juliano PJ. Intermediate term follow-up of calcaneal osteotomy and flexor digitorum longus transfer for treatment of posterior tibial tendon dysfunction. Foot Ankle Int 2002;23:1107-11.
- Wacker JT, Hennessy MS, Saxby TS. Calcaneal osteotomy and transfer of the tendon of flexor digitorum longus for stage II dysfunction of tibialis posterior. Three to five year results. J Bone Joint Surg Br 2002;84:54-8.
- Toolan BC, Sangeorzan BJ, Hansen ST Jr. Complex reconstruction for the treatment of dorsolateral peritalar subluxation of the foot. Early results after distraction arthrodesis of the calcaneocuboid joint in conjunction with stabilisation of, and transfer of the flexor digitorum longus tendon to, the midfoot to treat acquired pes planovalgus in adults. J Bone Joint Surg Am 1999;81:1545-60.
- 20. Madhav RT, Kampa RJ, Singh D, Angel JC. Cobb procedure and Rose calcaneal osteotomy for the treatment of tibialis posterior tendon dysfunction. Acta Orthop Belg 2009;75:64-9.
- 21. Knupp M, Hintermann B. The Cobb procedure for treatment of acquired flatfoot deformity associated with stage II insufficiency of the posterior tibial tendon. Foot Ankle Int 2007;28:416-21.
- Parsons S, Naim S, Richards PJ, McBride D. Correction and prevention of deformity in type II tibialis posterior dysfunction. Clin Orthop Relat Res 2010;468:1025-32.
- Osman AE, El-Gafary KA, Khalifa AA, El-Adly W, Fadle AA, Abubeih H. Medial displacement calcaneal osteotomy versus lateral column lengthening to treat stage II tibialis posterior tendon dysfunction, a prospective randomised controlled study. Foot (Edinb) 2021;47:101798.
- Lin JL, Balbas J, Richardson EG. Results of non-surgical treatment of Stage II posterior tibial tendon dysfunction: A 7- to 10-year followup. Foot Ankle Int 2008;29:781-6.
- Padulo J, Laffaye G, Chamari K, Concu A. Concentric and eccentric: Muscle contraction or exercise? Sports Health 2013;5:306.
- Burton I. Autoregulation in resistance training for lower limb tendinopathy: A potential method for addressing individual factors, intervention issues, and inadequate outcomes. Front Physiol 2021;12:704306.
- 27. Hody S, Croisier JL, Bury T, Rogister B, Leprince P. Eccentric muscle contractions: Risks and benefits. Front Physiol 2019;10:536.
- Ross MH, Smith MD, Mellor R, Vicenzino B. Exercise for posterior tibial tendon dysfunction: A systematic review of randomised clinical trials and clinical guidelines. BMJ Open Sport Exerc Med 2018;4:e000430.
- 29. Benton-Weil W, Weil LS Jr. The Cobb procedure for stage II posterior tibial tendon dysfunction. Clin Podiatr Med Surg 1999;16:471-7.
- Baravarian B, Zgonis T, Lowery C. Use of the Cobb procedure in the treatment of posterior tibial tendon dysfunction. Clin Podiatr Med Surg 2002;19:371-89.

How to cite this article: Adukia V, Trivedi R, Houchen-Wolloff L, Mangwani J, O'Neill S, Divall P, *et al.* Non-operative and operative management of posterior tibialis tendon dysfunction – A systematic review and meta-analysis. J Arthrosc Surg Sports Med. 2025;6:3-15. doi: 10.25259/JASSM_43_2024